SCREENING RESULTS: GRADING CLASSIFICATION

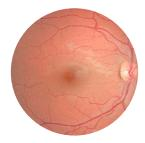

No Diabetic Retinopathy

- Images appear normal.



- small changes spotted but they aren't of concern. Sometimes features appear and disappear, so it doesn't necessarily mean there is a problem.

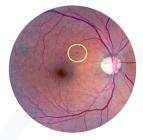

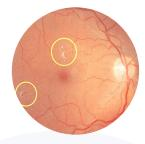

Diabetic maculopathy (Routine referral)

– Small changes spotted within the macular area. We may refer the patient to the hospital eye service for further investigation. For early-stage changes or less severe changes, the patient may continue to be monitored by diabetic eye screening in the community.

Preproliferative diabetic retinopathy (Routine referral)

- changes were spotted that need further investigation.
 We may refer the patient to the hospital eye service. For early-stage changes or less severe changes, the patient may continue to be monitored by diabetic eye screening in the community.

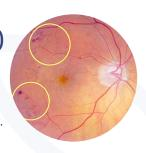



Sight Threatening Diabetic Retinopathy (Urgent referral)

large changes were spotted that need prompt further investigation.
 We will refer the patient quickly to the hospital eye service to ensure no more damage is caused.



 occasionally during the screening test we will find non-diabetic eye conditions. We will refer patients to the hospital if needed and report our findings to your GP as they may already be aware of the condition.



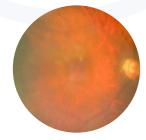

Unassessable Results

– there are a number of reasons why we may get an unassessable image for example, the lens of the eye is too cloudy due to cataract. We will refer you for a Slit Lamp examination, which allows a Specialist to assess the back of your eye.

INHEALTH INTELLIGENCE